# Iatrogenic pneumothorax



# Iatrogenic pneumothorax in a dog

3yo, MN, Yorkshire Terrier

This patient developed an oesophageal perforation during endoscopic retrieval of a foreign body and subsequently underwent thoracotomy with oesophageal repair.



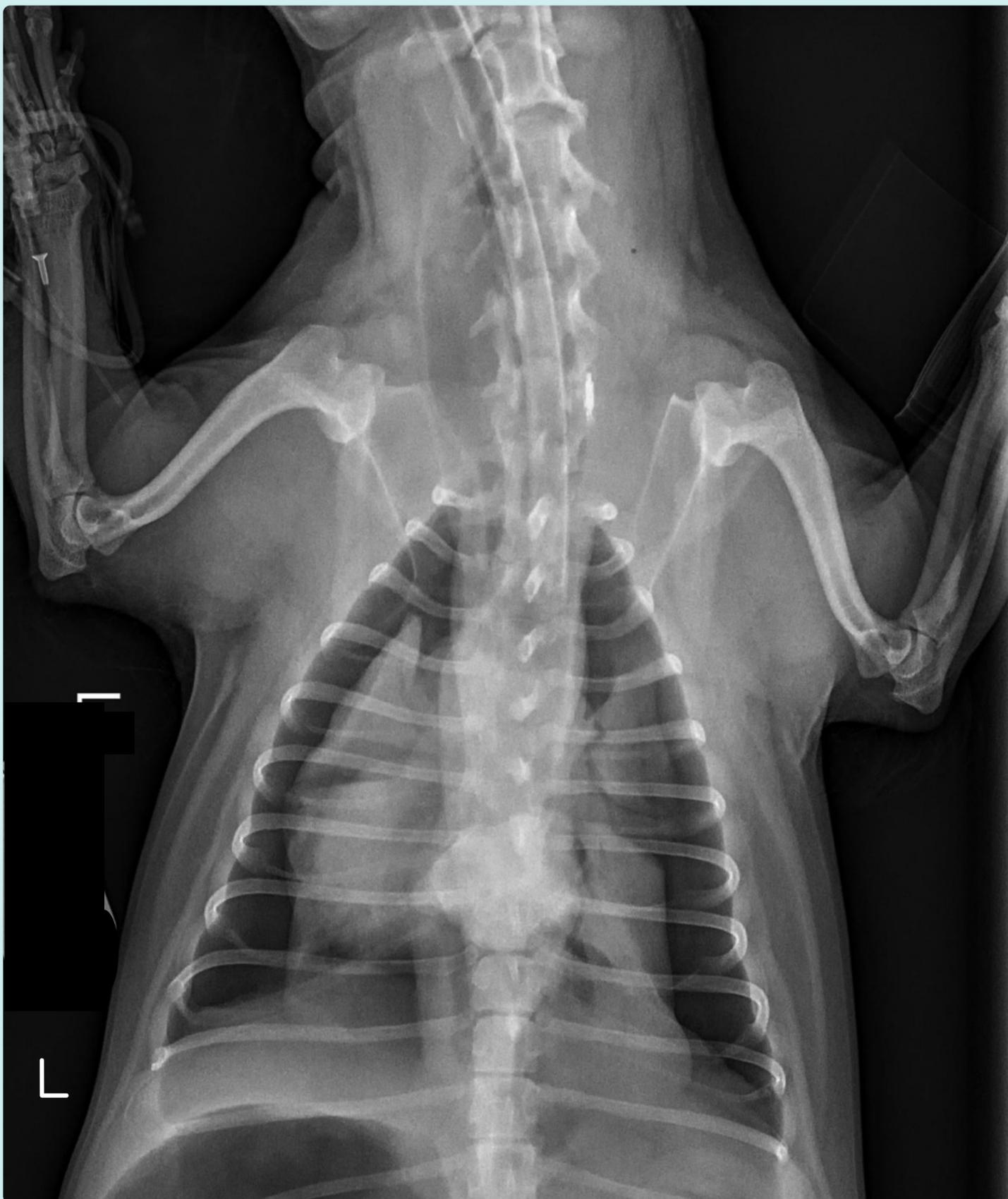

# Iatrogenic pneumothorax in a dog

3yo, MN, Yorkshire Terrier

This patient developed an oesophageal perforation during endoscopic retrieval of a foreign body and subsequently underwent thoracotomy with oesophageal repair.

