Mango pip ingestion

A dark teal silhouette of a dog, possibly a pit bull or similar breed, standing and facing right. The dog is positioned between the words 'Mango' and 'pip ingestion' in the main title.

Mango pip ingestion in a dog

These mango pips were successfully removed endoscopically.

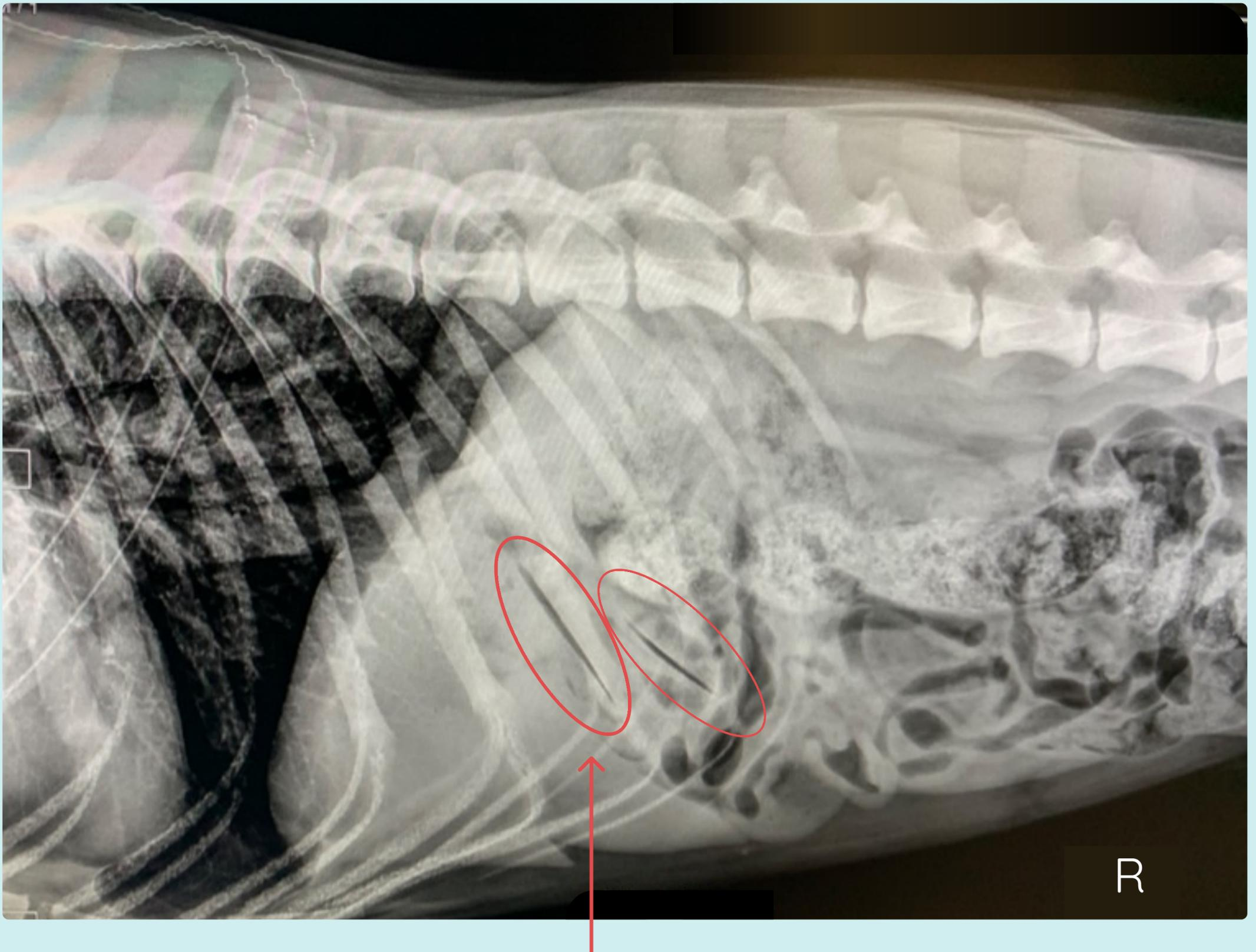

Mango pips within
the stomach

Mango pip ingestion in a dog

10yo, FS, Corgi

These mango pips were successfully removed endoscopically.



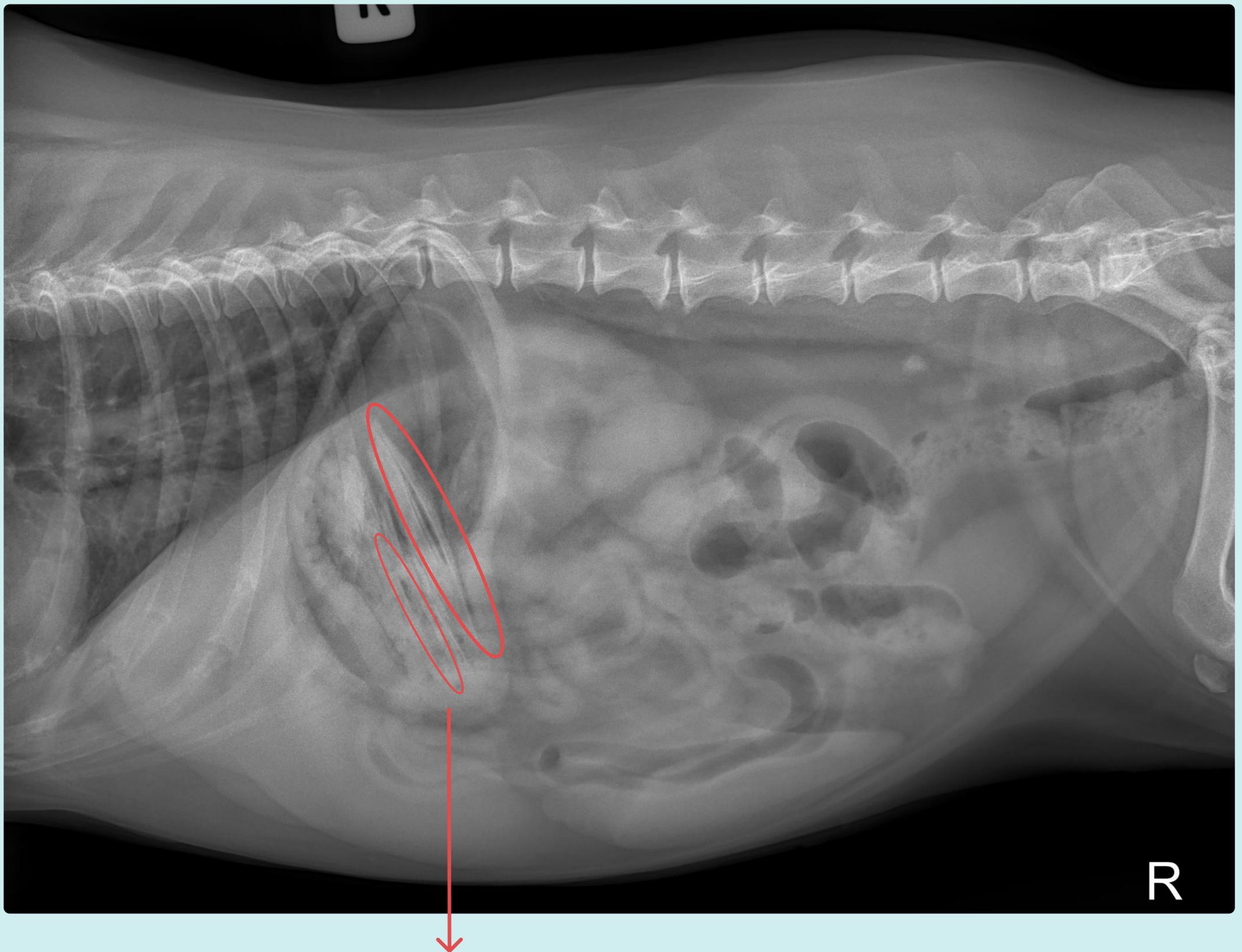

Mango pips within
the stomach