



Pneumoperitoneum

Pneumoperitoneum in a cat

10yo, FS, Exotic short hair

This cat underwent exploratory laparotomy, confirming a duodenal perforation. The site was debrided, primarily closed, and sampled for histopathology, which revealed no evidence of neoplasia.



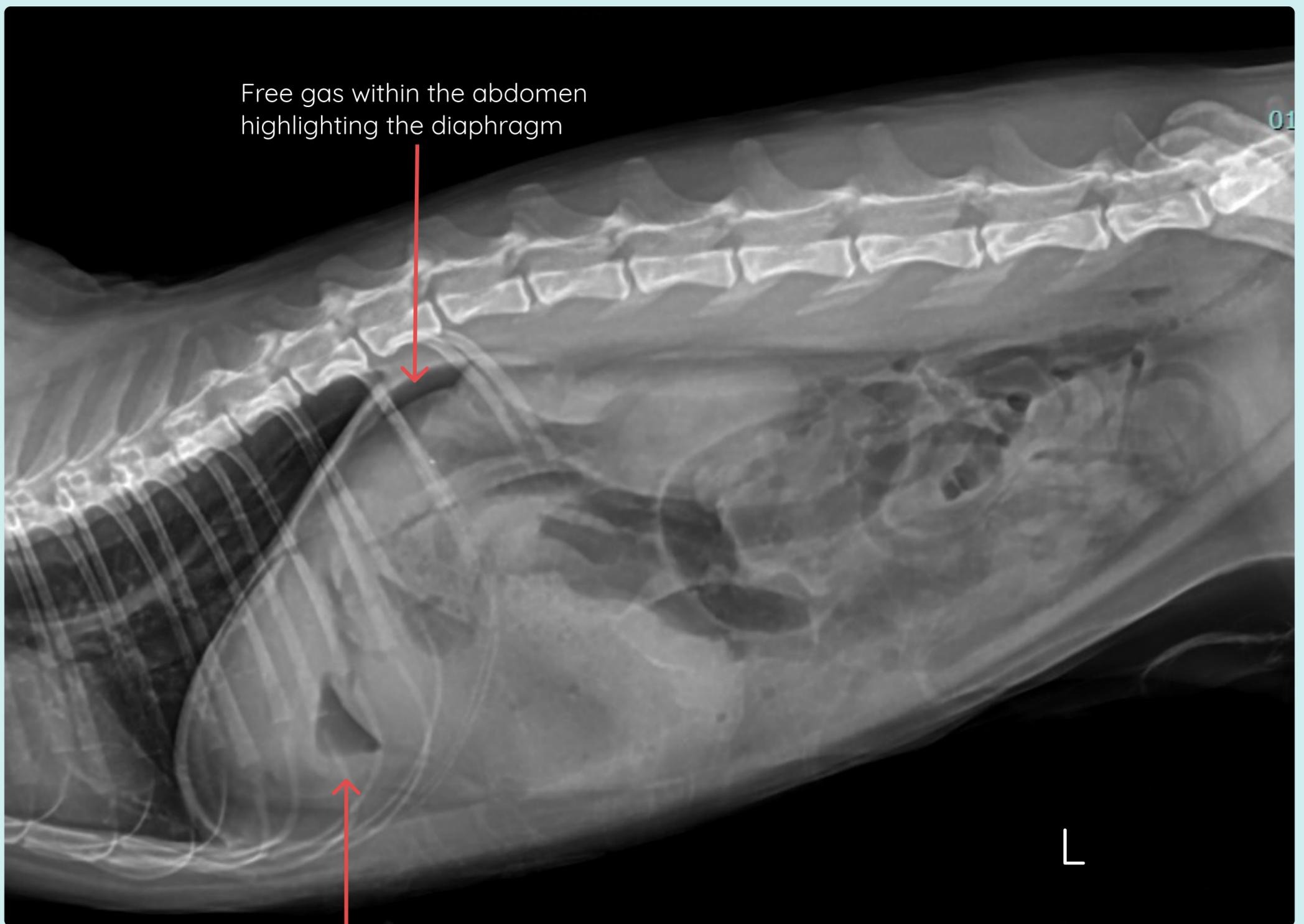

Free gas within the abdomen
highlighting the diaphragm

Free gas within the abdomen
in an unnatural shape

Pneumoperitoneum in a cat

1yo, FS, Maincoon

This cat underwent exploratory laparotomy, confirming a duodenal perforation. The site was debrided, primarily closed, and sampled for histopathology, which revealed no evidence of neoplasia.



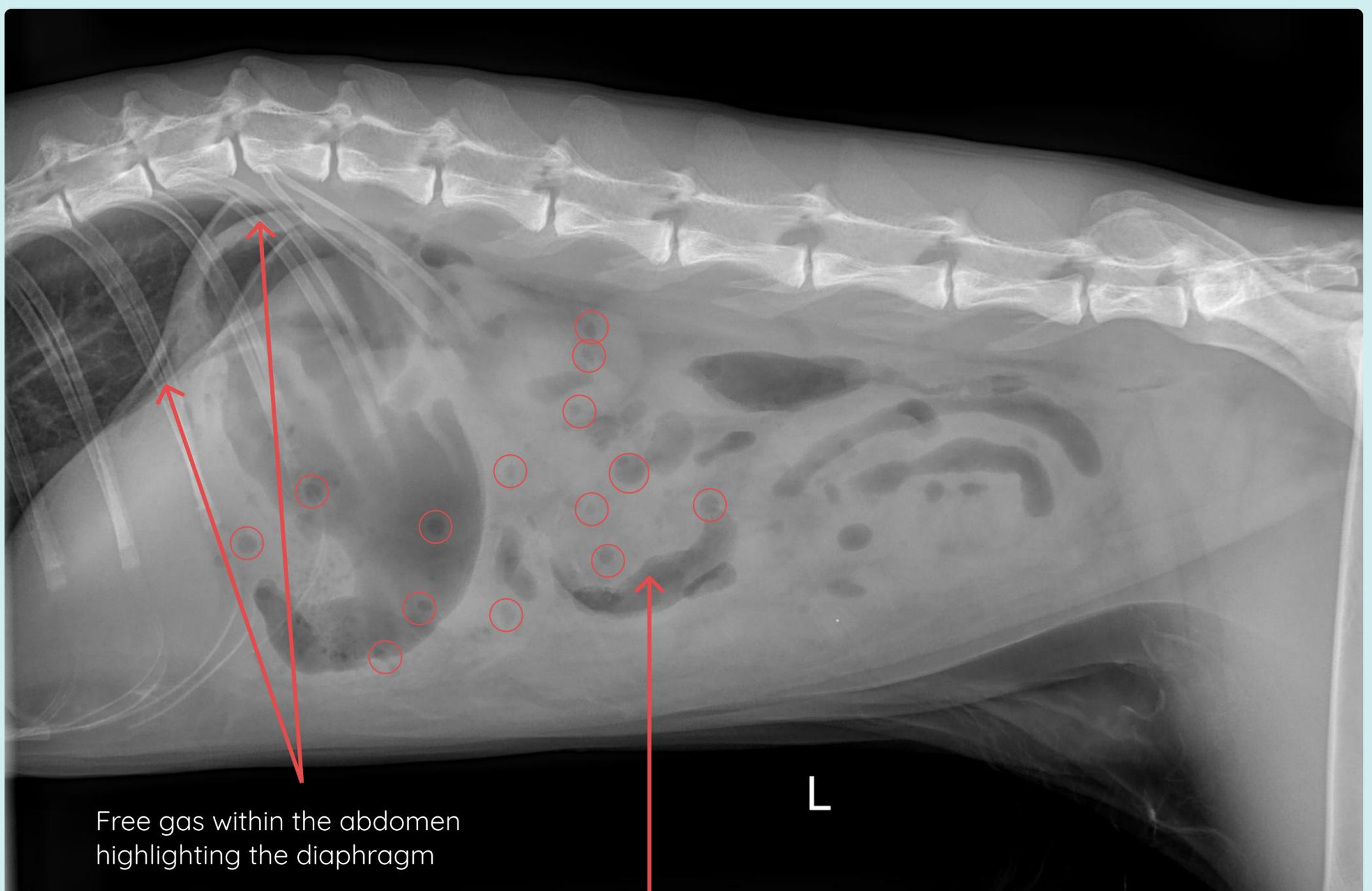

Free gas bubbles dotted
throughout the abdomen
(circled in red)