Sand ingestion



Sand ingestion in a dog

An enterotomy was performed to remove the majority of sand that had become impacted within the small intestine.



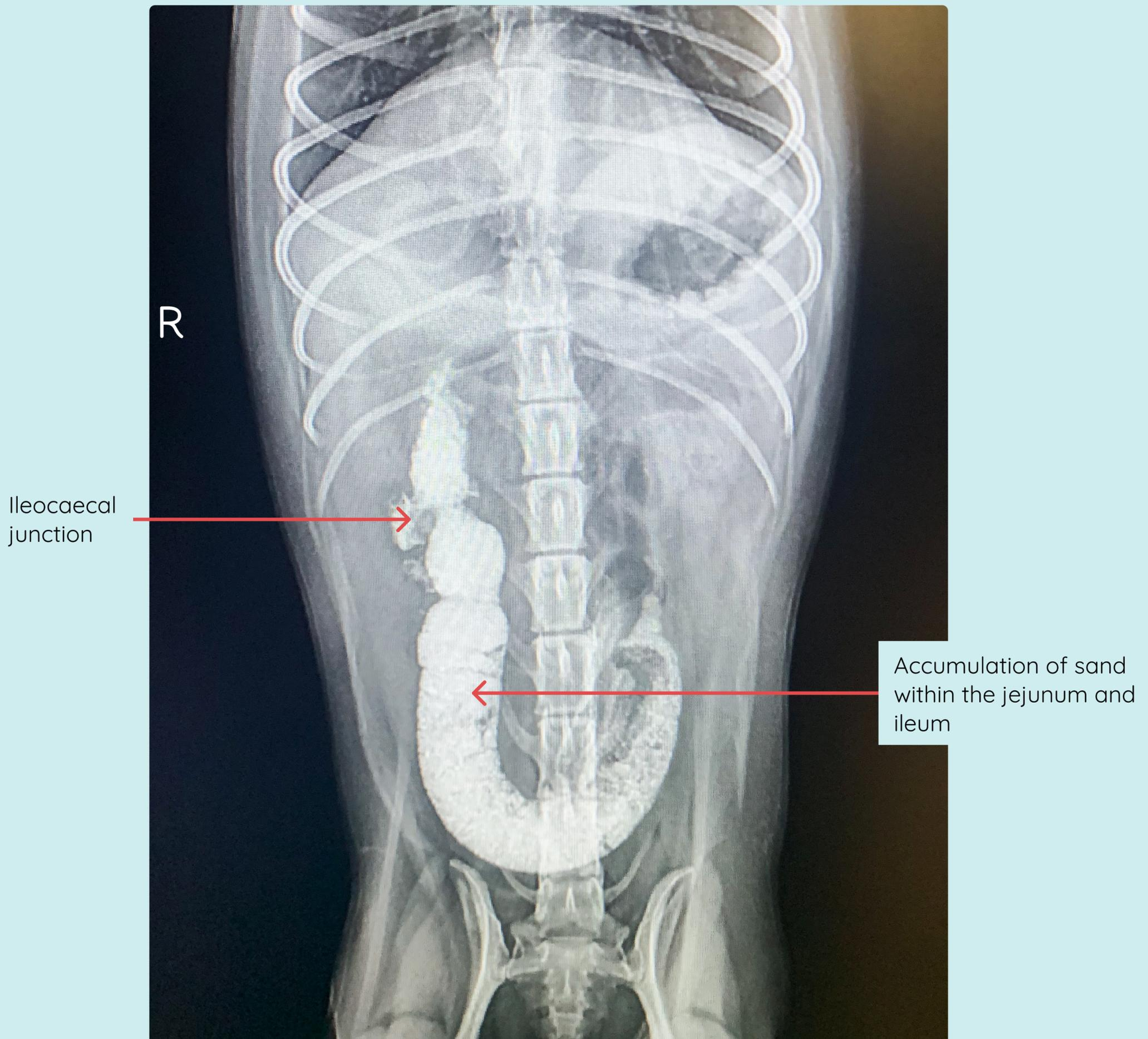

Sand ingestion in a dog

An enterotomy was performed to remove the majority of sand that had become impacted within the small intestine.



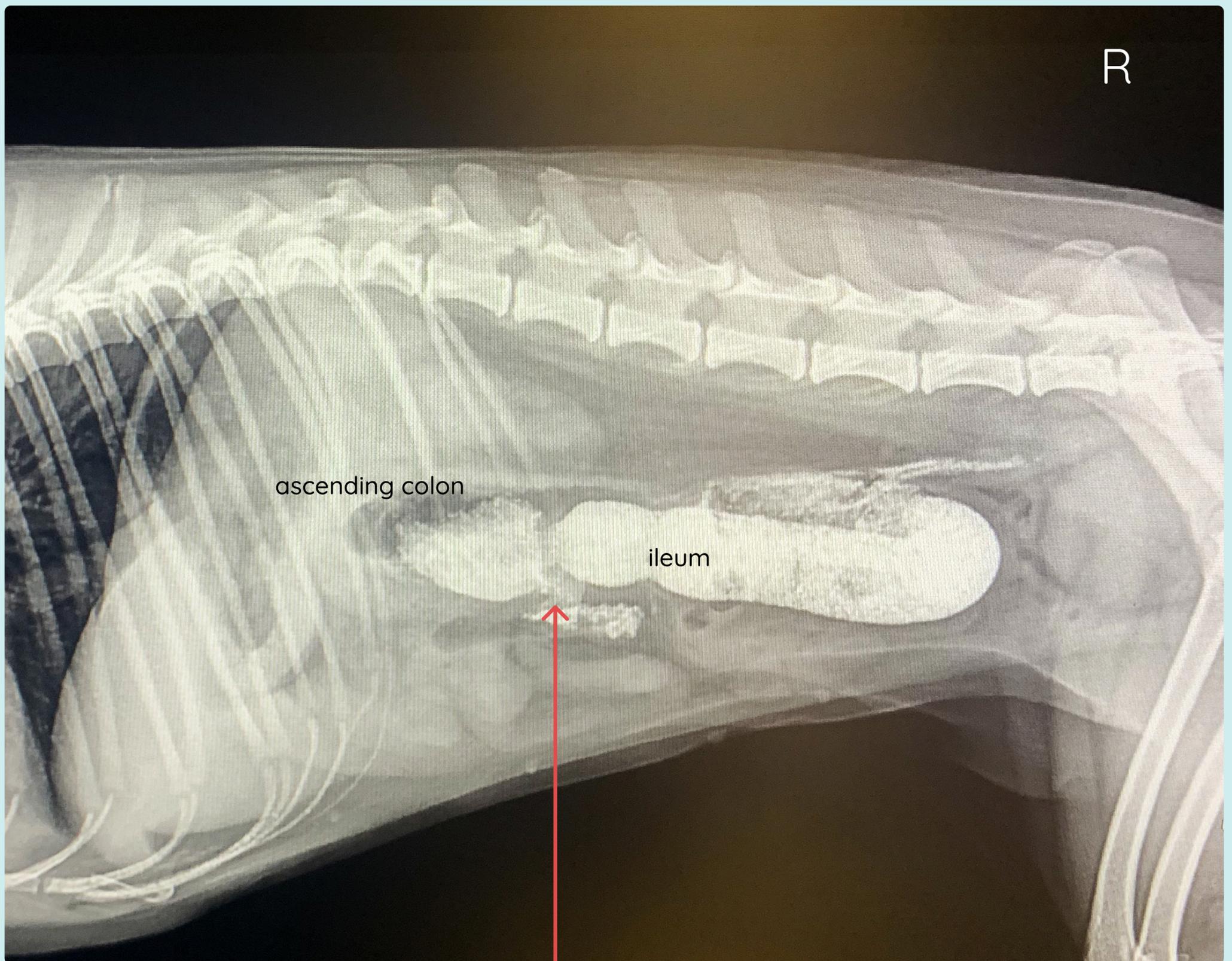

Ileocaecal
junction