

Pill popper foreign body

A dark teal silhouette of a cat sitting, positioned to the right of the word "popper" in the main title.

Pill popper foreign body in a cat

1.5yo, FS, Domestic shorthair

Accidental ingestion of a pill popper occurred during home medication administration by the owner. Induction of emesis was successful, and the foreign object was recovered.

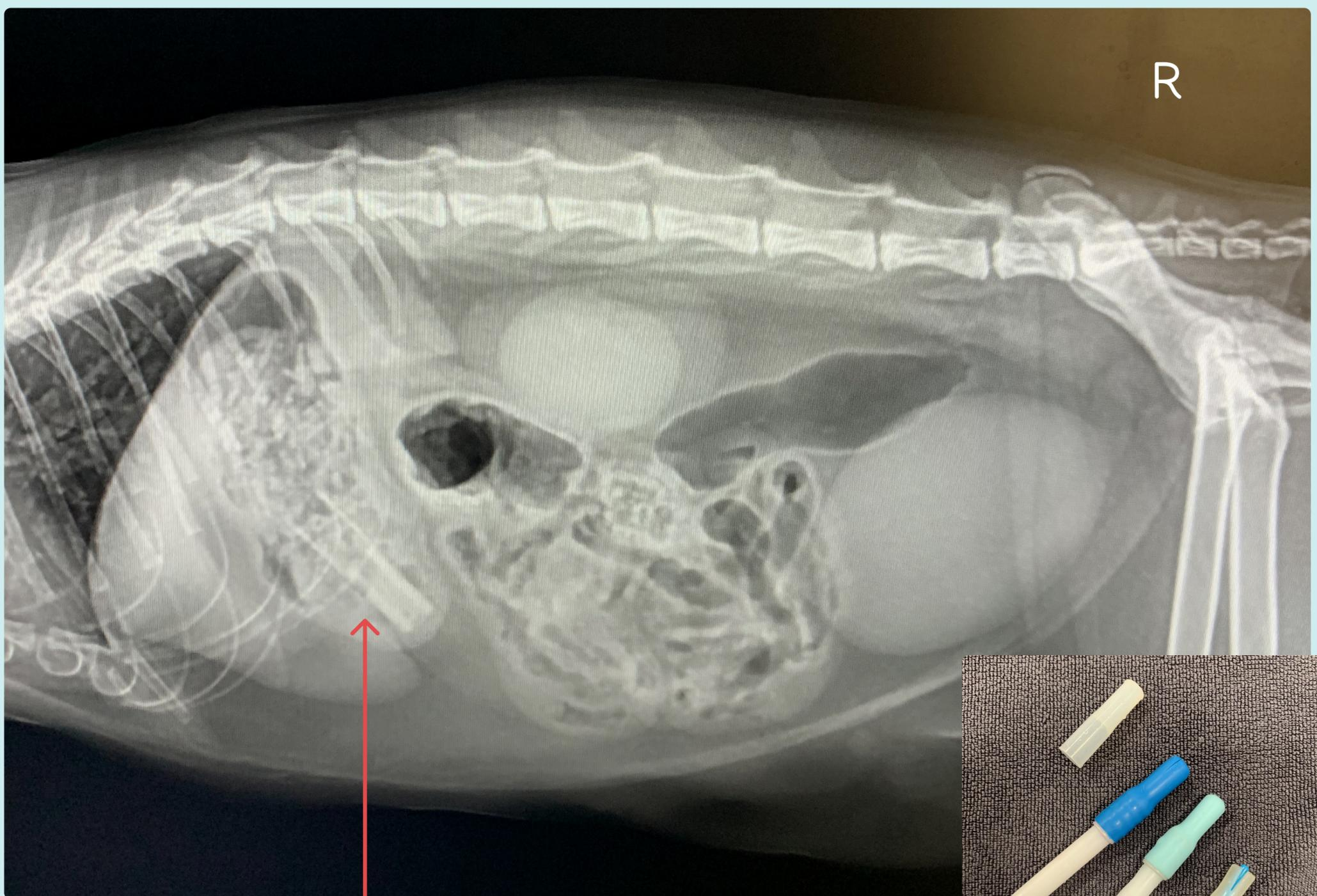

Pill popper within the stomach

Pill popper foreign body in a cat

7yo, MN, Exotic Shorthair

Accidental ingestion of a pill popper occurred during home medication administration by the owner. The foreign body was successfully removed endoscopically.



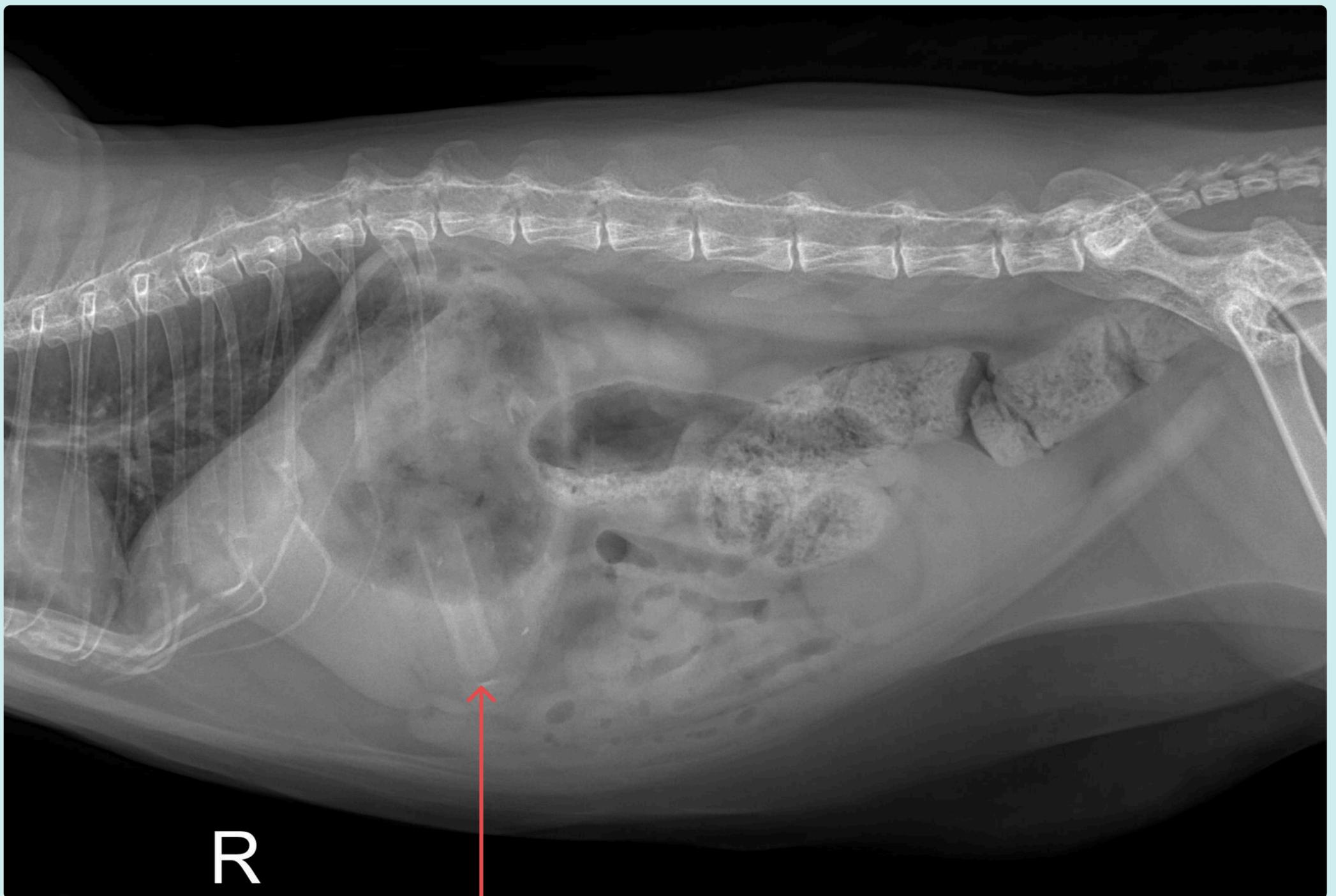

Pill popper within the stomach